



The potential role of MR-guided adaptive radiotherapy in pediatric oncology: Results from a SIOPE-COG survey

Enrica Seravalli ^{a,*}, Petra S. Kroon ^{a,1}, John M. Buatti ^b, Matthew D. Hall ^c, Henry C. Mandeville ^d, Karen J. Marcus ^e, Cem Onal ^f, Enis Ozyar ^g, Arnold C. Paulino ^h, Frank Paulsen ⁱ, Daniel Saunders ^j, Derek S. Tsang ^k, Suzanne L. Wolden ^l, Geert O. Janssens ^{a,m}

^a Department of Radiation Oncology, University Medical Center Utrecht, Utrecht, The Netherlands

^b Departments of Radiation Oncology, University of Iowa, Iowa City, USA

^c Department of Radiation Oncology, Miami Cancer Institute, Miami, FL, USA

^d Department of Radiotherapy, The Royal Marsden Hospital and Institute of Cancer Research, Sutton, United Kingdom

^e Dana-Farber/Boston Children's Cancer and Blood Disorders Center, Boston, MA, USA

^f Department of Radiation Oncology, Baskent University, Ankara, Turkey

^g Department of Radiation Oncology, Acibadem Mehmet Ali Aydinlar University, Istanbul, Turkey

^h Department of Radiation Oncology, The University of Texas MD Anderson Cancer Center, USA

ⁱ Department of Radiation Oncology, University Hospital Tuebingen, Tuebingen, Germany

^j The Christie NHS Foundation Trust, Manchester, UK

^k Radiation Medicine Program, University Health Network – Princess Margaret Cancer Centre, Toronto, Canada

^l Department of Radiation Oncology, Memorial Sloan Kettering Cancer Center, NY, USA

^m Princess Máxima Center for Pediatric Oncology, Utrecht, The Netherlands

ARTICLE INFO

Keywords:

MR-guided radiotherapy

Pediatrics

Toxicity

Outcome

Adaptive radiotherapy

ABSTRACT

Background and purpose: Magnetic resonance guided radiotherapy (MRgRT) has been successfully implemented for several routine clinical applications in adult patients. The purpose of this study is to map the potential benefit of MRgRT on toxicity reduction and outcome in pediatric patients treated with curative intent for primary and metastatic sites.

Materials and methods: Between May and August 2020, a survey was distributed among SIOPE- and COG-affiliated radiotherapy departments, treating at least 25 pediatrics patients annually and being (candidate) users of a MRgRT system. The survey consisted of a table with 45 rows (clinical scenarios for primary (n = 28) and metastatic (n = 17) tumors) and 7 columns (toxicity reduction, outcome improvement, PTV margin reduction, target volume daily adaptation, online re-planning, intrafraction motion compensation and on-board functional imaging) and the option to answer by 'yes/no'. Afterwards, the Dutch national radiotherapy cohort was used to estimate the percentage of pediatric treatments that may benefit from MRgRT.

Results: The survey was completed by 12/17 (71% response rate) institutions meeting the survey inclusion criteria. Responders indicated an 'expected benefit' from MRgRT for toxicity/outcome in 7% (for thoracic lymphomas and abdominal rhabdomyosarcomas)/0% and 18% (for mediastinal lymph nodes, lymph nodes located in the liver/splenic hilum, and liver metastases)/0% of the considered scenarios for the primary and metastatic tumor sites, respectively, and a 'possible benefit' was estimated in 64%/46% and 47%/59% of the scenarios. When translating the survey outcome into a clinical perspective a toxicity/outcome benefit, either expected or possible, was anticipated for 55%/24% of primary sites and 62%/38% of the metastatic sites.

Conclusion: Although the benefit of MRgRT in pediatric radiation oncology is estimated to be modest, the potential role for reducing toxicity and improving clinical outcomes warrants further investigation. This fits best within the context of prospective studies or registration trials.

* Corresponding author.

E-mail address: E.Seravalli@umcutrecht.nl (E. Seravalli).

¹ Joint first authors.

<https://doi.org/10.1016/j.ctro.2021.05.008>

Received 15 March 2021; Received in revised form 22 May 2021; Accepted 24 May 2021

Available online 4 June 2021

2405-6308/© 2021 The Author(s). Published by Elsevier B.V. on behalf of European Society for Radiotherapy and Oncology. This is an open access article under

the CC BY-NC-ND license (<http://creativecommons.org/licenses/by-nc-nd/4.0/>).

Table 1

Percentage of survey responders (N = 12) expecting a benefit for the five functionalities of MRgRT compared to CBCT-guided photon or proton therapy for different areas in the body and corresponding pediatric tumor scenarios. A percentage of $\leq 25\%$ (=3/12) was marked as ‘no’ benefit, a percentage between 25% and 75% was assigned to a ‘maybe benefit’ (in *italic*), and $\geq 75\%$ (=9/12) as ‘expected clinical benefit’ (in **bold**).

Brain	PTV margin reduction	Daily adaptation of the target volume delineation	Online replanning for optimal OAR sparing	Compensation for intrafraction motion	Functional imaging during the session
Primary RT, type diffuse midline glioma	33%	0%	0%	17%	58%
Primary RT, type craniopharyngioma	42%	50%	42%	17%	33%
Post-operative with tumor in situ, type posterior fossa ependymoma	50%	17%	25%	17%	50%
Post-operative with tumor in situ, type craniopharyngioma	42%	42%	42%	17%	33%
Post-operative without tumor in situ, type high-grade glioma	33%	25%	25%	17%	50%
Craniospinal RT, no macroscopic tumor in situ	8%	0%	8%	25%	17%
Craniospinal RT, with metastatic lesions in situ	33%	25%	42%	25%	25%
Head & Neck					
Primary RT, type parameningeal rhabdomyosarcoma	50%	33%	50%	17%	58%
Primary RT, type nasopharynx	42%	58%	50%	17%	50%
Post-operative RT, type parotid gland	33%	0%	25%	17%	8%
Post-operative RT, type neuroblastoma	25%	8%	42%	25%	8%
Thorax					
Primary RT, type mediastinal germ cell tumor	67%	67%	67%	67%	50%
Primary RT, type lymphoma	75%	67%	67%	67%	50%
Post-operative RT, type Ewing sarcoma arising from rib	50%	33%	33%	67%	8%
Whole lung RT with tumor in situ, type mets from Ewing or Wilms	17%	17%	33%	42%	25%
Whole lung RT without tumor in situ, type Ewing or Wilms	17%	17%	33%	42%	17%
Abdomen					
Primary RT, type rhabdomyosarcoma	100%	75%	83%	67%	58%
Post-operative RT with tumor in situ, type neuroblastoma	83%	50%	83%	58%	50%
Post-operative RT without tumor in situ, type Wilms tumor or neuroblastoma	50%	17%	58%	42%	0%
Whole abdomen irradiation with tumor in situ, type rhabdomyosarcoma or desmoplastic small blue round cell tumor	17%	25%	42%	50%	42%
Whole abdomen irradiation without tumor in situ, type Wilms tumor	8%	8%	33%	33%	0%
Pelvis					
Primary RT, type Ewing of pelvic bones	58%	67%	75%	33%	50%
Primary RT, type rhabdomyosarcoma of prostate/bladder region	83%	75%	83%	58%	58%
Post-operative RT, type Ewing of pelvic bones	17%	17%	42%	17%	17%
Post-operative RT, type rhabdomyosarcoma of prostate/bladder region	50%	50%	67%	58%	17%
Extremities					
Primary or pre-operative RT, type rhabdomyosarcoma or Ewing sarcoma	75%	42%	33%	25%	42%
Post-operative with tumor in situ, type rhabdomyosarcoma or Ewing sarcoma	58%	25%	33%	25%	42%
Post-operative without tumor in situ, type rhabdomyosarcoma or Ewing sarcoma	33%	8%	17%	17%	8%

1. Introduction

MRgRT combines magnetic resonance imaging with a radiation therapy unit, allowing real-time MR-imaging, including functional imaging, improved soft-tissue contrast of target volumes and organs at risk (OARs) before, during and after treatment delivery, and online adaptive re-planning if necessary. Re-planning is particularly useful for sites affected by inter- and intrafraction motion.

R-IDEAL phase 0 studies, defined as radiotherapy (RT) predicate studies [1], demonstrate that a clinical gain of MRgRT is expected by [2–6]: (1) a reduction of the planning target volume (PTV) expansion; (2) better sparing of the OARs; and/or the (3) possibility of online daily functional MR imaging. Early clinical results show that MRgRT has been successfully implemented with a re-planning and quality assurance (QA) workflow suitable for routine clinical application [7–10]. Typically

reported times for MRgRT treatment delivery, when a new plan is generated on the daily anatomy, ranges between 40 and 50 min per fraction [11–13]. Two thirds of the total treatment time per fraction consists of patient set-up, MR imaging, MR registration with pre-treatment imaging, daily delineation, re-planning and plan QA. Reductions in PTV margins and improvements in sparing OARs are potentially achievable with MRgRT compared to a cone beam computed tomography (CBCT) guided workflow [10,14].

Current applications for magnetic resonance guided radiotherapy (MRgRT) are focused on adults, particularly for moving targets in the abdomen and pelvis, while MRgRT in pediatrics is limited to two case-reports [15,16]. The first addresses the treatment of a 3-year old girl with a rhabdomyosarcoma near the diaphragm which illustrates how the treated volume was reduced by MRgRT [15] while the second describes the treatment of a 1.5-years old male with a rhabdoid tumor of

Table 2

Percentage of survey responders (N = 12) expecting a benefit for the five functionalities of MRgRT compared to CBCT-guided photon or proton therapy for five metastatic tumor sites in pediatrics treated with a curative intent. A percentage of $\leq 25\%$ (=3/12) was marked as 'no benefit', a percentage between 25% and 75% was assigned to 'maybe benefit' (in *italic*) and $\geq 75\%$ (=9/12) as 'expected clinical benefit' (in **bold**).

Brain	PTV margin reduction	Daily adaptation of the target volume delineation	Online replanning for optimal OAR sparing	Compensation for intrafraction motion	Functional imaging during the session
Primary RT, 1–3 metastases	33%	33%	25%	17%	25%
Primary RT, >3 metastases	17%	25%	33%	8%	17%
Post-operative RT, (1 metastasis)	58%	42%	42%	8%	0%
Lymph node					
Head & neck region, primary RT	67%	58%	58%	42%	50%
Mediastinum, primary RT	92%	75%	92%	75%	67%
Upper abdomen, para-aortic region, primary RT	92%	67%	100%	75%	42%
Upper abdomen, liver/splenic hilum, primary RT	92%	83%	92%	83%	50%
Pelvic region, iliac nodes, primary RT	75%	58%	83%	58%	50%
Inguinal region, primary RT	67%	50%	58%	42%	42%
Lung					
Primary RT, lung mets (independent of whole lung RT)	67%	67%	67%	83%	25%
Liver					
Primary RT, liver mets (independent of whole liver RT)	100%	75%	67%	92%	50%
Bone(marrow)					
Orbit	25%	17%	33%	17%	8%
Skull base	17%	0%	17%	8%	8%
Skull (flat bone)	8%	0%	8%	8%	8%
Vertebra	33%	8%	25%	8%	8%
Pelvic bone	17%	0%	17%	8%	8%
Extremity bones, like humerus, femur, tibia.	8%	0%	8%	8%	8%

the liver illustrating the possibility of hypofractionation by the online adaptive workflow [16].

MRgRT is a new technology on the market and as for all new techniques the added value has to be assessed. Whether MRgRT can enhance the dosimetric therapeutic index in pediatrics by minimizing the treatment volumes through improved soft-tissue visualization, daily online plan adaptation, real-time motion management, or daily functional MRI hasn't been evaluated yet. Given the differences in treatment scenarios between adults and children the knowledge acquired for adults cannot be directly translated to the pediatric situations. In fact, unlike adults, the vast majority of pediatric patients with abdominal tumors like neuroblastoma and Wilms' tumors receives radiotherapy in the post-operative setting, where there is no gross tumor to target or visualize. In patients with residual tumors, the availability of on-board functional imaging (DWI, ADC) may help to individualize the treatment fractions [17–20]. Although rarely integrated in current pediatric protocols, a comprehensive local approach including adiotherapy to metastatic sites in children, in line with tackling oligometastatic disease in adults, is an interesting option for upcoming study protocols [25]. Therefore, in our opinion assessing the added value of MRgRT is essential to understand for which indications this technology should be introduced/used.

Moreover, literature is limited to two cases with rhabdomyosarcoma however, for the broad spectrum of childhood tumors no data are published. Therefore, the vision of an international group of pediatric radiation oncologists on the potentially added value of MRgRT on toxicity reduction and outcome improvement is important.

The purpose of this study is to estimate the potential benefit of MRgRT for pediatric patients treated with a curative intent on primary and metastatic lesions by sharing a survey among (candidate) users of MRgRT systems across SIOPE and COG-affiliated radiotherapy departments.

2. Materials and methods

2.1. International survey

Between May and August 2020, a digital survey was distributed by email to SIOPE and COG-affiliated radiation oncologists working at European, US, and Canadian institutions that treat at least 25 pediatrics patients with radiotherapy per year and had purchased a MRgRT system. Departments were identified through the ViewRay website (<https://viewray.com/>) for MRIdian and the Atlantic MR-Linac consortium member list for Elekta Unity users [21]. Only one responder, a radiation oncologist, per institution was asked to fill in and return the survey.

The questionnaire, consisting of a table with 45 rows (scenarios) and 7 columns, was designed to understand the perceived potential value of MRgRT for pediatric tumors treated with curative intent. Primary tumors were assigned to six areas of the body: brain, head and neck, thorax, abdomen, pelvis and extremities. For each area common pediatric radiotherapy (RT) scenarios were defined, comprising a total of 28 scenarios across these six areas (Table 1). In addition, five metastatic tumor sites were defined: brain, lymph node, liver and lung metastases and bone (marrow) metastases with 17 common scenarios (Table 2).

For each scenario, respondents were asked to indicate 'yes' or 'no' if a benefit for MRgRT was expected in reducing toxicity or improving clinical outcome when compared to a CBCT-guided photon or proton therapy workflow. In addition, participants were asked to indicate 'yes' or 'no' for each tumor scenario if a benefit for MRgRT was expected due to: 1) PTV margin reduction; 2) daily adaptation of the target volume delineation; 3) online re-planning for optimal OARs sparing; 4) compensation for intrafraction motion and 5) functional imaging during the session.

Five additional questions addressed potential barriers of using MRgRT in pediatric patients and one question about missing clinical applications that had not been addressed in the survey.

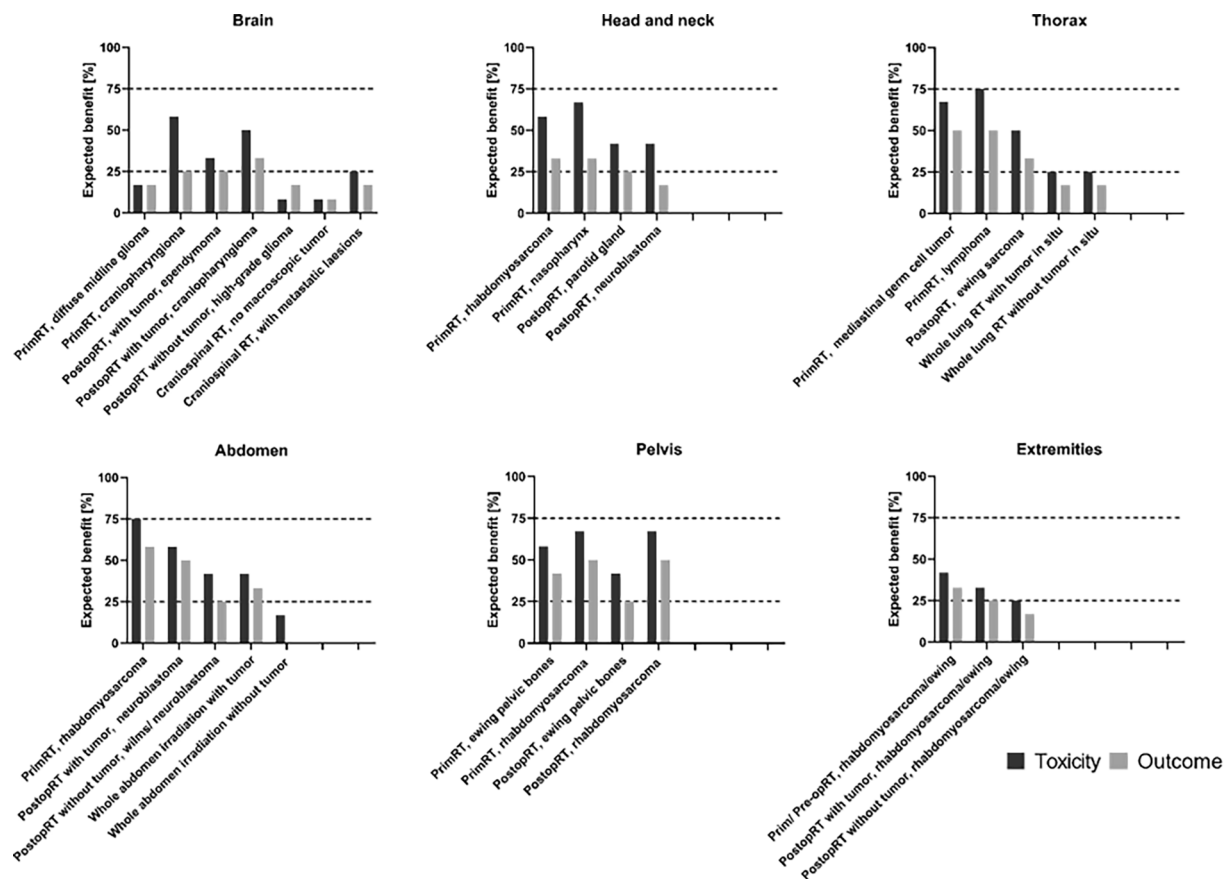

Fig. 1. Illustration of expected benefit from MRgRT for primary pediatric tumor sites. Percentage of responders ($N = 12$) expecting a benefit of toxicity reduction or clinical outcome improvement by the use of MRgRT compared to a CBCT-guided photon or proton therapy for different areas in the body and common pediatric tumor scenarios. A percentage of $\leq 25\%$, $25\text{--}75\%$ and $\geq 75\%$ were considered as ‘no’, ‘possible’, and ‘expected clinical benefit’, respectively. PrimRT = primary radiotherapy, PostopRT = post operative radiotherapy.

3. Quantification of benefit

Allocation of expected benefits was subdivided in three categories: when $\leq 25\%$, $25\text{--}75\%$, or $\geq 75\%$ of the responders answered ‘yes’, the expected benefit for that scenario was allocated as ‘no expected benefit’, ‘possible expected benefit’, and ‘expected benefit’, respectively. With this approach, a benefit indication was obtained for each scenario.

To put the results of the survey into a clinical perspective, an estimate has been made of the percentage of pediatric patients fitting the categories of ‘yes’, ‘maybe’ and ‘no’ expected benefit using the Dutch national cohort of pediatric cancer patients treated with curative intent using photon therapy at UMC Utrecht and proton therapy at UMC Groningen between January and December 2019. Pediatric Oncology in the Netherlands is centralized at the Prinses Máxima Center (<https://www.prinsesmaximacentrum.nl/en>) and radiotherapy is provided by the two mentioned institutes. The use of the Dutch national cohort data for the purpose of this study has been approved by the local ethical committee (approval number WAG/mb/20/500028).

4. Results

In total, 12 out of 17 institutions meeting the survey criteria returned the questionnaire (71% response rate) coming from six countries, of which three had already treated children while nine were candidate users of MRIdian or Unity at the time of questionnaire completion, respectively. The responders answered all questions.

For the primary tumor sites, the responders indicated an expected benefit ($\geq 75\%$ answering ‘yes’) from MRgRT on toxicity reduction in 2/28 (7%) of the scenarios considered, including thoracic lymphomas and

rhabdomyosarcomas located in the (upper) abdomen (Fig. 1). As reported in Table 1, the expected benefit from MRgRT for primary RT of thoracic lymphoma was explained by PTV margin reduction, daily adaptation of target volumes, online re-planning for optimal sparing of OARs, intrafraction motion management, and functional imaging during each fraction. For abdominal rhabdomyosarcoma the estimated benefits were PTV margin reduction, online re-planning for optimal sparing of OARs, daily adaptation of the target volumes, intrafraction motion management, and functional imaging during each fraction.

A benefit of MRgRT on technical aspects such as PTV margin reduction, daily target volume adaptation, online replanning, intrafraction motion compensation was indicated for primary RT of rhabdomyosarcoma of the prostate/bladder region, post-operative RT with tumor in situ like neuroblastoma, and primary or pre-operative RT like rhabdomyosarcoma or Ewing sarcoma in the extremities. However, responders do not expect any translation into clinical benefit for these indications.

‘No’ benefit for reducing toxicity (with $\leq 25\%$ of responders indicating ‘yes’) was expected in 8/28 (29%) of the considered scenarios, mainly located in the brain. A ‘possible benefit’ was indicated by participants in 18/28 (64%) of the scenarios. These primary tumor scenarios were mainly located in the head and neck, abdominal and pelvic region.

None of the primary tumor scenarios scored $\geq 75\%$ for expected clinical benefit for improved clinical outcome. However, 46% (13/28) of the scenarios were classified as a ‘possible benefit’ such as patients with residual masses in the thorax, abdomen, or pelvis. ‘No’ benefit was expected for 54% (15/28) of the primary tumor scenarios (e.g., post-operative irradiation of neuroblastoma, and Wilms’ tumor following

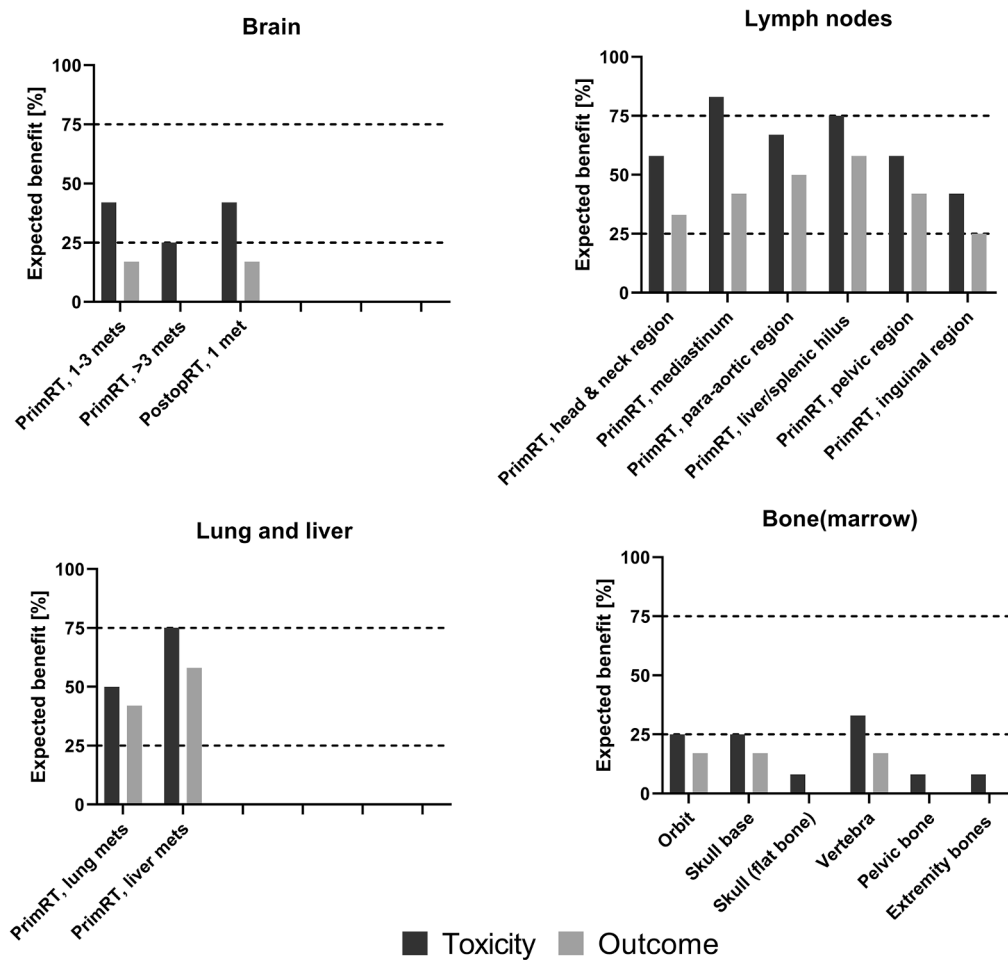

Fig. 2. Illustration of expected benefit from MRgRT for metastatic tumor sites from pediatric tumors. Percentage of responders ($N = 12$) expecting a benefit of toxicity reduction or clinical outcome improvement by the use of MRgRT compared to a CBCT-guided photon or proton therapy for the considered metastatic tumor sites from pediatric cancers. A percentage of $\leq 25\%$ ($=3/12$) was marked as 'no benefit', a percentage between 25% and 75% was assigned to a 'possible benefit' and $\geq 75\%$ ($=9/12$) as 'expected clinical benefit'. PrimRT = primary radiotherapy, PostopRT = post operative radiotherapy, Pre-opRT = pre operative radiotherapy.

gross total resection).

For the metastatic tumor sites treated with curative intent, responders indicated an expected benefit ($\geq 75\%$ indicating 'yes') for MRgRT in reducing toxicity in 3/17 (18%) scenarios. These scenarios were mediastinal lymph nodes, lymph nodes located in the liver/splenic hilum, and liver metastases (Fig. 2). For primary RT of lymph nodes located in the thorax or liver/splenic hilum, a benefit from reducing toxicity was expected because of PTV margin reduction, daily adaptation of target volumes, online re-planning for optimal sparing of OARs, and intrafraction motion management (Table 2). For patients with liver metastases, MRgRT was expected to have a benefit due to PTV margin reduction, intra-fraction motion management, and daily adaptation of target volumes. No benefit for toxicity reduction ($\leq 25\%$ indicating 'yes') was expected in 6/17 considered scenarios, mainly bone metastasis, while a 'possible benefit' was expected in 8/17 scenarios, including lymph node sites in head and neck, para-aortal, pelvic and inguinal region, and brain/lung metastases.

None of the responders expected a clear clinical outcome benefit for MRgRT in all the considered metastatic scenarios. In 10/17 scenarios, a 'possible benefit' was expected, generally for irradiation of lymph node sites.

Concerns about the additional burden posed by the MRgRT workflow and the inherent features of MRgRT were indicated by a large number of respondents. This included the possible need for additional anesthesia (71%), the longer treatment times (63%), the fact that online recontouring may not always be feasible due to the highly-complex target volumes (58%), and the risk of hearing damage in case of treatment of head and neck sites due to the fact that a headset can not be used (42%).

Quantification of benefit was performed by modeling the application of MRgRT in the 157 pediatric patients treated in the Netherlands with curative intent using photons ($N = 113$, UMC Utrecht) and protons ($N = 44$, UMC Groningen) in 2019. Applying the aforementioned three benefit categories (no, possible, yes), an expected ('yes') benefit for reducing toxicity or improving clinical outcome was assigned to 6% and 0% of the primary sites, and 7% and 0% of the metastatic sites. A possible benefit for reducing toxicity or improving clinical outcome was estimated for 49%/24%, and 55%/38% of the primary and metastases sites, respectively (Fig. 3).

5. Discussion

The results of this international survey, focusing on the potential toxicity reduction and clinical outcome benefit afforded by the use of MRgRT for pediatric patients treated with curative intent, demonstrate a perceived marginal anticipated advantage when compared to CBCT-guided photon and proton treatments in selected scenarios. A clinical benefit was expected from toxicity reduction in patients with rhabdomyosarcoma arising in the abdomen, lymphoma or lymph nodes in the mediastinum, lymph nodes near the liver/splenic hilum, and liver metastases in $\geq 75\%$ of the survey respondents.

Even if for thoracic lymphoma a clinical benefit of MRgRT is expected it must be noted that MRI use in lung has lagged behind because of inherent barriers arising from the physics of the lung itself. However, with new MRI sequences and the application of functional imaging, utility for this imaging technique in the thorax region is emerging [22–23]. Nevertheless, radiotherapy for (Hodgkin or non-Hodgkin) lymphomas is given after induction chemotherapy at a moment that

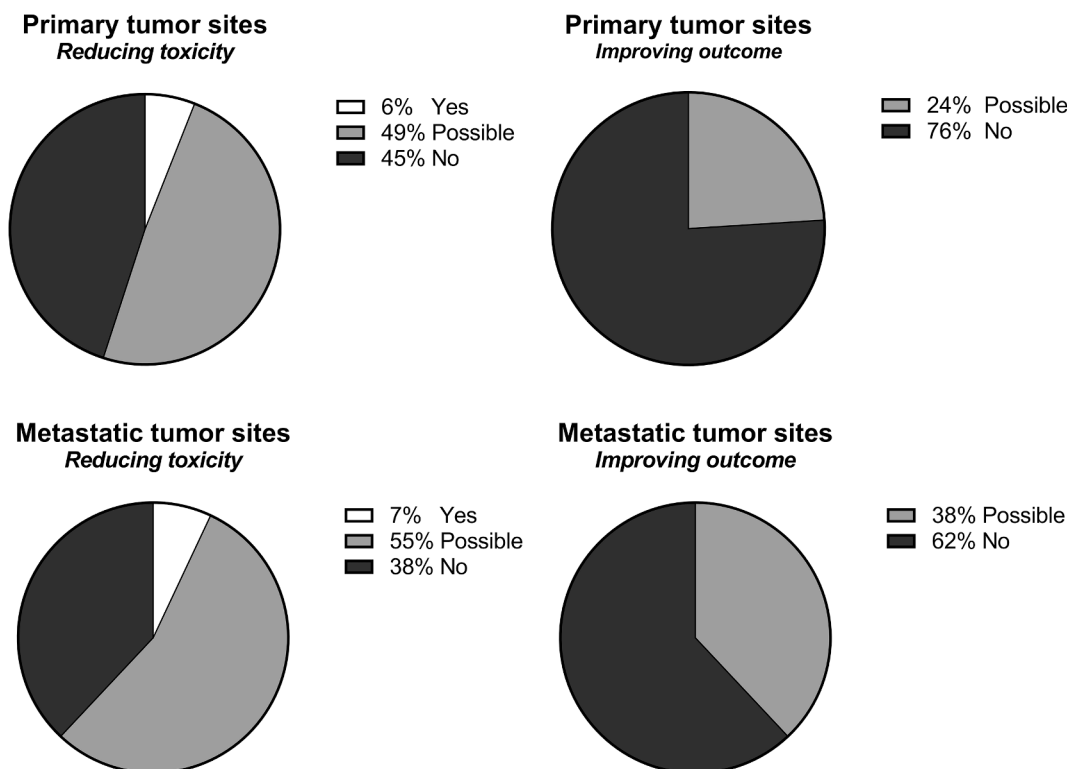

Fig. 3. Expected percentage of pediatric indications which may benefit of MRgRT, based on numbers from the Dutch national cohort (2019) and divided into primary and metastatic tumor sites.

almost no or limited volume change is expected during the radiotherapy course. Therefore online target volume adaptation is rarely indicated in a setting of curative intent.

In adults, the potential disease sites that may derive clinical benefit from MRgRT roughly correspond to the ones observed in this survey on pediatric tumors. Winkel and colleagues reported that using MRgRT PTV margins could be reduced and that fewer unplanned violations of high-dose criteria were observed with MRgRT– compared to CBCT-based treatments in 20 stereotactic body RT (SBRT) courses for lymph node metastases [10]. Tetar and colleagues demonstrated that the MRgRT workflow allowed PTV margin reduction in prostate cancer SBRT through superior soft-tissue visualization in combination with intra-fraction motion management [12]. Also, for SBRT liver metastases, motion management with gating has been successfully used in MRgRT [24].

In contrast to adults, low patient numbers, complex and post-operative target volumes like Wilms' tumors and rhabdomyosarcoma, elongated field sizes as observed in Hodgkin lymphoma and the lack of well-established hypofractionation regimens to treat primary or oligo-metastatic disease, hamper the easy implementation of MRgRT in the field of pediatric oncology [25,26]. In addition, technical advances are clearly needed in order to make MRgRT more attractive for the pediatric patient population. For example, a larger field size and a faster volume delineation process, perhaps through implementing deep-learning methods, higher dose rates, and arc delivery techniques may reduce the duration of treatment sessions and improve utilization in pediatric patients [27–30]. Moreover, arc delivery is desired for highly conformal dose distributions in line with intensity modulated arc techniques available on CBCT machines. Also, the role of MR-guided functional imaging in pediatric tumors should be further explored [31–33]. However, the most important question is if this will increase at least the perception of a potential benefit regarding toxicity reduction and outcome improvement.

There is data on offline adaptive RT planning using MR, in contrast to

the online, daily, real-time workflow of MRgRT. Data by Merchant et al. have demonstrated the important role of weekly MR surveillance examinations in children with craniopharyngioma receiving RT to allow for re-planning in the case of cystic change during the course of treatment [34]. Similarly, ad hoc offline MR may be used to inform the need for proton re-planning in pediatric patients with intracranial or extracranial tumors [35]. However, cystic changes occurring in between MRI examinations can be missed for a number of fractions, hence the potential benefit of daily MR imaging. In addition, several departments might not have easy access to MRI imaging making logistics for weekly imaging difficult.

One of the possible burdens of pediatric MRgRT is the additional need for anesthesia due to daily patient positioning in a narrow bore and longer treatment fractions when compared to a CBCT-workflow. Although longer sessions may also occur with proton therapy, the long-term effects of daily anesthesia on children have yet to be fully established, since concern for adverse late effects involving cognitive function, language, emotional reactivity, and anxiety has raised in recent publications [36–38]. In addition, anesthesia significantly increases treatment and financial burden [39]. Another challenge is the patient's inaccessibility to the anesthesiologist following placement in the MR Linac scanner in the case of airway problems [40]. The presence of a magnetic field also necessitates use of MR and radiotherapy-compatible anesthesia equipment, with particular attention to infusion pumps and inhalational anesthetic equipment [41].

Possible hazards from the static magnetic field exposure that could follow the treatment on a MRgRT platform do not differ from the ones that could arise from any other MR simulation (<http://www.mrisafety.com/>). Patients with reprogrammable ventriculo-peritoneal shunts may comprise a subset of patients that will have significant barriers to use MRgRT. In addition, acoustic noise is a well-known cause of discomfort during MRI. When hearing protection devices such as ear-plugs/earmuffs/headphones are not properly used, the subject is at risk of permanent hearing damage. In principle, these devices should provide

sufficient protection if correctly worn [42]. However, this is not always the case for patients with small ear canals, neonates, and patients in immobilization masks undergoing MR-guided RT. In particular, MRgRT patients repetitively exposed to MRI are at risk of reaching critical levels of cumulative noise doses, especially during a long course of fractionated MRgRT [43,44].

One potential limitation of this survey is that the results relied on the knowledge of twelve respondents, of which the majority are candidate users of MRgRT, who might have limited experience with MRgRT. However, we posit that the participating radiation oncologists are all experienced with pediatric RT, believe in MRgRT and therefore are best qualified to evaluate the potential role of MRgRT in pediatrics. Another limitation is the limited clinical experience of the responders with MRgRT for children so the results of the survey are not really based on practice. However, the conclusions are based on the best of knowledge available at the moment of writing on this topic. A response rate of 71% is comparable to response rates in other publications based on survey results like e.g. Huijskens [25]. Therefore, it is considered sufficient to roughly estimate the added value of MRgRT for pediatrics. The quantification of the percentage of patients that may benefit from MRgRT is based on a population-based dataset, more particularly the Dutch national cohort of children treated at the UMC Utrecht and UMC Groningen within or following SIOPE- and COG-protocols in 2019. Therefore, it is expected that the number of cases per tumor scenario mentioned is also representative for other countries/institutes.

Given the limited annual number of candidate cases for MRgRT, it is of utmost importance to share experiences among users in order to bridge the gap of knowledge on the application of MRgRT in pediatric oncology. A consortium-based collaboration will be necessary to validate the clinical benefits of this new technology.

6. Conclusions

At present, the published scope of MRgRT in pediatric patients is limited to two case reports. Compared to CBCT-guided photon or proton treatments, expert opinions of pediatric radiation oncologists suggest that MRgRT may reduce toxicity in a subgroup of primary and metastatic sites. The survey identified a sizeable pool of potential indications marked as 'interesting to explore'. Therefore, we conclude that there is a need to perform clinical studies investigating the potential benefits of MRgRT in pediatric oncology. To accelerate this process, an international consortium of investigators evaluating MRgRT in pediatrics will be established.

Funding

KiKa (Children Cancer Free) Foundation, grant number 343.

Declaration of Competing Interest

Dr. Hall reports an Honorarium from Accuray, Inc for Serving on the Scientific Review Committee, AERO 2019 Meeting. All other authors declared that there are no conflict of interest.

References

- Verkooijen HM, Kerkmeijer LGW, Fuller CD, Huddart R, Faivre-Finn C, Verheij M, et al. R-IDEAL: A framework for systematic clinical evaluation of technical innovations in radiation oncology. *Front Oncol* 2017;7. <https://doi.org/10.3389/fonc.2017.00059>.
- Cao Y, Tseng CL, Balter JM, Teng F, Parmar HA, Sahgal A, 2017, MR-guided radiation therapy: transformative technology and its role in the central nervous system. *Neuro-Oncology*, 19(2), ii16–ii29. <https://dx.doi.org/10.1093/neuonc/nox006>.
- Henke L, Kashani R, Yang D, Zhao T, Green O, Olsen L, et al. Simulated online adaptive magnetic resonance-guided stereotactic body radiation therapy for the treatment of oligometastatic disease of the abdomen and central thorax: Characterization of potential advantages. *Int J Radiat Oncol Biol Phys* 2016;96(5): 1078–86. <https://doi.org/10.1016/j.ijrobp.2016.08.036>.
- Vestergaard A, Hafeez S, Muren LP, Nill S, Hoyer M, Hansen VN, et al. The potential of MRI-guided online adaptive re-optimisation in radiotherapy of urinary bladder cancer. *Radiother Oncol* 2016;118(1):154–9. <https://doi.org/10.1016/j.radonc.2015.11.003>.
- Winkel D, Kroon PS, Werensteijn-Honingh AM, Bol GH, Raaymakers BW, Jürgenliemk-Schulz IM. Simulated dosimetric impact of online replanning for stereotactic body radiation therapy of lymph node oligometastases on the 1.5T MR-linac. *Acta Oncol* 2018;57(12):1705–12. <https://doi.org/10.1080/0284186X.2018.1512152>.
- Yang Y, Cao M, Sheng Ke, Gao Yu, Chen A, Kamrava M, et al. Longitudinal diffusion MRI for treatment response assessment: Preliminary experience using an MRI-guided tri-cobalt 60 radiotherapy system. *Med Phys* 2016;43(3):1369–73. <https://doi.org/10.1118/1.4942381>.
- Acharya S, Fischer-Valuck BW, Kashani R, Parikh P, Yang D, Zhao T, et al. Online magnetic resonance image guided adaptive radiation therapy: First clinical applications. *Int J Radiat Oncol Biol Phys* 2016;94(2):394–403. <https://doi.org/10.1016/j.ijrobp.2015.10.015>.
- Chin S, Eccles CL, McWilliam A, Chuter R, Walker E, Whitehurst P, et al. Magnetic resonance-guided radiation therapy: A review. *J Med Imag Radiation Oncol* 2020; 64(1):163–77. <https://doi.org/10.1111/jmiv.11011>.
- Hunt A, Hanson I, Dunlop A, Barnes H, Bower L, Chick J, et al. Feasibility of magnetic resonance guided radiotherapy for the treatment of bladder cancer. *Clin Transl Radiat Oncol* 2020;25:46–51. <https://doi.org/10.1016/j.ctro.2020.09.002>.
- Winkel D, Bol GH, Werensteijn-Honingh AM, Intven MPW, Eppinga WSC, Hes J, et al. Target coverage and dose criteria based evaluation of the first clinical 1.5T MR-linac SBRT treatments of lymph node oligometastases compared with conventional CBCT-linac treatment. *Radiother Oncol* 2020;146:118–25. <https://doi.org/10.1016/j.radonc.2020.02.011>.
- de Muinck Keizer DM, Kerkmeijer LGW, Willigenburg T, van Lier ALHMW, Hartogh MDD, van der Voort van Zyp JRN, et al. Prostate intrafraction motion during the preparation and delivery of MR-guided radiotherapy sessions on a 1.5T MR-Linac. *Radiother Oncol* 2020;151:88–94. <https://doi.org/10.1016/j.radonc.2020.06.044>.
- Tetar SU, Bruynzeel AME, Lagerwaard FJ, Slotman BJ, Bohoudi O, Palacios MA. Clinical implementation of magnetic resonance imaging guided adaptive radiotherapy for localized prostate cancer. *Phys Imag Radiat Oncol* 2019;9 (February):69–76. <https://doi.org/10.1016/j.phro.2019.02.002>.
- Güngör G, Serbez İ, Temur B, Gür G, Kayalılar N, Mustafayev TZ, et al. Time analysis of online adaptive magnetic resonance-guided radiation therapy workflow according to anatomical sites. *Practical Radiat Oncol* 2020;1–11. <https://doi.org/10.1016/j.ppro.2020.07.003>.
- Dunlop A, Mitchell A, Tree A, Barnes H, Bower L, Chick J, et al. Daily adaptive radiotherapy for patients with prostate cancer using a high field MR-linac: Initial clinical experiences and assessment of delivered doses compared to a C-arm linac. *Clin Transl Radiat Oncol* 2020;23:35–42. <https://doi.org/10.1016/j.ctro.2020.04.011>.
- Henke LE, Green OL, Schiff J, Rodriguez VL, Mutic S, Michalski J, et al. First reported case of pediatric radiation treatment with magnetic resonance image guided radiation therapy. *Adv Radiat Oncol* 2019;4(2):233–6. <https://doi.org/10.1016/j.adro.2019.01.008>.
- Egriboyun ES, Ugurluer G, Corapcioglu FV, Celik L, Gungor G, Atalar B, et al. accepted, Magnetic resonance image-guided stereotactic body radiation therapy for liver rhabdoid tumor in infancy: A case report. *J Med Imag Radiat Sci*.
- Leibfarth S, Winter RM, Lyng H, Zips D, Thorwarth D. Potentials and challenges of diffusion-weighted magnetic resonance imaging in radiotherapy. *Clin Transl Radiat Oncol* 2018;13:29–37. <https://doi.org/10.1016/j.ctro.2018.09.002>.
- Datta A, Aznar MC, Dubec M, Parker GJM, O'Connor JPB. Delivering functional imaging on the MRI-Linac: Current challenges and potential solutions. *Clin Oncol* 2018;30(11):702–10. <https://doi.org/10.1016/j.clon.2018.08.005>.
- Houdt PJ, Saeed H, Thorwarth D, Fuller CD, Hall WA, McDonald BA, et al., 2021, Integration of quantitative imaging biomarkers in clinical trials for MR-guided radiotherapy: Conceptual guidance for multicenter studies from the MR-Linac Consortium Imaging Biomarker Working Group, accepted in *European Journal of Cancer*.
- Kooreman ES, van Houdt PJ, Keesman R, Pos FJ, van Pelt VWJ, Nowee ME, et al. ADC measurements on the Unity MR-linac - A recommendation on behalf of the Elekta Unity MR-linac consortium. *Radiother Oncol* 2020;153:106–13.
- Kerkmeijer LGW, Fuller CD, Verkooijen HM, Verheij M, Choudhury A, Harrington KJ, et al. The MRI-linear accelerator consortium: Evidence-based clinical introduction of an innovation in radiation oncology: connecting researchers, methodology, data collection, quality assurance, and technical development. *Front Oncol* 2016;6. <https://doi.org/10.3389/fonc.2016.00215>.
- Sim AJ, Kaza E, Singer L, Rosenberg SA, 2020. A review of the role of MRI in diagnosis and treatment of early stage lung cancer. *Clin Transl Radiat Oncol*. 24: 16–22. <https://dx.doi.org/10.1016/j.ctro.2020.06.002>.
- Crockett CB, Samson P, Chuter R, Dubec M, Faivre-Finn C, Green OL, et al. Initial clinical experience of MR-guided radiotherapy for non-small cell lung cancer. *Front Oncol*. 2021;11. <https://doi.org/10.3389/fonc.2021.617681>.
- Feldman AM, Modh A, Glide-Hurst C, Chetty LJ, Movsas B. Real-time magnetic resonance-guided liver stereotactic body radiation therapy: An institutional report using a magnetic resonance-linac system. *Cureus* 2019;11(9). <https://doi.org/10.7759/cureus.5774>.
- Huijskens SC, Kroon PS, Gaze MN, Gandola L, Bolle S, Supiot S, et al., 2021. Radical radiotherapy for paediatric solid tumour metastases: An overview of current European protocols and outcomes of a SIOPE multicenter survey. *Eur J Cancer*, 145(2020), 121–131. <https://dx.doi.org/10.1016/j.ejca.2020.12.004>.

- [26] Janssens GO, Melchior P, Mul J, Saunders D, Bolle S, Cameron AL, et al. The SIOP-Renal Tumour Study Group consensus statement on flank target volume delineation for highly conformal radiotherapy. *Lancet Child Adolesc Health* 2020;4(11):846–52. [https://doi.org/10.1016/S2352-4642\(20\)30183-8](https://doi.org/10.1016/S2352-4642(20)30183-8).
- [27] Cardenas CE, Yang J, Anderson BM, Court LE, Brock KB. Advances in auto-segmentation. *Semin Radiat Oncol* 2019;29(3):185–97. <https://doi.org/10.1016/j.semradonc.2019.02.001>.
- [28] Savenije MHF, Maspero M, Sikkes GG, Der Voort V, Van Zyp JRN, Kotte ANTJ, et al. Clinical implementation of MRI-based organs-at-risk auto-segmentation with convolutional networks for prostate radiotherapy. *Radiat Oncol* 2020;15(1):1–12. <https://doi.org/10.1186/s13014-020-01528-0>.
- [29] Song Y, Hu J, Wu Q, Xu F, Nie S, Zhao Y, et al. Automatic delineation of the clinical target volume and organs at risk by deep learning for rectal cancer postoperative radiotherapy. *Radiother Oncol* 2020;145:186–92. <https://doi.org/10.1016/j.radonc.2020.01.020>.
- [30] Müller S, Farag I, Weickert J, Braun Y, Lollert A, Dobberstein J, et al. Benchmarking Wilms' tumor in multisequence MRI data: why does current clinical practice fail? Which popular segmentation algorithms perform well? *J Med Imaging* 2019;6(03):1. <https://doi.org/10.1117/1.jmi.6.3.034001>.
- [31] Baranska D, Matera K, Podgorski M, Gorska-Chrzastek M, Krajewska K, Trelinska J, et al. Feasibility of diffusion-weighted imaging with DWIBS in staging Hodgkin lymphoma in pediatric patients: comparison with PET/CT. *Magn Reson Mater Phys Biol Med* 2019;32(3):381–90. <https://doi.org/10.1007/s10334-018-0726-4>.
- [32] Chavhan GB, Caro-Dominguez P. Diffusion-weighted imaging in pediatric body magnetic resonance imaging. *Pediatr Radiol* 2016;46(6):847–57. <https://doi.org/10.1007/s00247-016-3573-3>.
- [33] Manias KA, Gill SK, MacPherson L, Foster K, Oates A, Peet AC. Magnetic resonance imaging based functional imaging in paediatric oncology. *Eur J Cancer* 2017;72:251–65. <https://doi.org/10.1016/j.ejca.2016.10.037>.
- [34] Merchant TE, Kun LE, Hua C-H, Wu S, Xiong X, Sanford RA, et al. Disease control after reduced volume conformal and intensity modulated radiation therapy for childhood craniopharyngioma. *Int J Radiat Oncol Biol Phys* 2013;85(4):e187–92. <https://doi.org/10.1016/j.ijrobp.2012.10.030>.
- [35] Acharya S, Wang C, Quesada S, Gargone MA, Ates O, Uh J, et al. Adaptive proton therapy for pediatric patients: Improving the quality of the delivered plan with on-treatment MRI. *Int J Radiat Oncol Biol Phys* 2021;109(1):242–51. <https://doi.org/10.1016/j.ijrobp.2020.08.036>.
- [36] Raper J, Alvarado MC, Murphy KL, Baxter MG. Multiple anesthetic exposure in infant monkeys alters emotional reactivity to an acute stressor. *Anesthesiology* 2015;123(5):1084–92. <https://doi.org/10.1097/ALN.0000000000000851>.
- [37] Seiler G, De Vol E, Khafaga Y, Gregory B, Al-Shabanah M, Valmores A, et al. Evaluation of the safety and efficacy of repeated sedations for the radiotherapy of young children with cancer: A prospective study of 1033 consecutive sedations. *Int J Radiat Oncol Biol Phys* 2001;49(3):771–83. [https://doi.org/10.1016/S0360-3016\(00\)01357-2](https://doi.org/10.1016/S0360-3016(00)01357-2).
- [38] Ing C, DiMaggio C, Whitehouse A, Hegarty MK, Brady J, von Ungern-Sternberg BS, et al. Long-term differences in language and cognitive function after childhood exposure to anesthesia. *Pediatrics* 2012;130(3):e476–85. <https://doi.org/10.1542/peds.2011-3822>.
- [39] Fortney JT, Halperin EC, Hertz CM, Schulman SR. Clinical investigation pediatric tumors anesthesia for pediatric external beam radiation therapy. *44(3)*; 1999: 587–591.
- [40] Gooden CK, Dilos B. Anesthesia for magnetic resonance imaging. *Int Anesthesiol Clin*, 41(2); 2003: 29–37.
- [41] Salerno S, Granata C, Trapanese M, Cannata V, Curione D, Rossi Espagnet MC, et al. Is MRI imaging in pediatric age totally safe? A critical appraisal. *Radiol Med* 2018; 123(9):695–702. <https://doi.org/10.1007/s11547-018-0896-1>.
- [42] Salvi R, Sheppard A. Is noise in the MR imager a significant risk factor for hearing loss? *Radiology* 2018;286(2):609–10. <https://doi.org/10.1148/radiol.201717222>.
- [43] Amaro E, Williams SCR, Shergill SS, Fu CHY, MacSweeney M, Picchioni MM, et al. Acoustic noise and functional magnetic resonance imaging: Current strategies and future prospects. *J Magn Reson Imaging* 2002;16(5):497–510. [https://doi.org/10.1002/\(ISSN\)1522-258610.1002/jmri.v16:510.1002/jmri.10186](https://doi.org/10.1002/(ISSN)1522-258610.1002/jmri.v16:510.1002/jmri.10186).
- [44] Gallagher HL, Bjorn VS, McKinley RL. Attenuation performance of double hearing protection devices. *Proc Meetings Acoust* 2011;11(2010). <https://doi.org/10.1121/1.3626895>.